

Study of Auto-Antibodies in Egyptian Non-B, Non-C Chronic Hepatitis Patients

Maged Bahgat¹, Mohamed Emam¹, Mohamed M. Refaey¹, Waleed A. Abd-Eldayem¹, Mahmoud W. Emara², Hosam I. El-Sharkawy³, Amany Emara⁴, Hayam Heeba⁵, Mohamed R. Akl⁶

¹ Tropical Medicine Department, Faculty of Medicine, Zagazig University, Egypt.

² Pathology Department, Faculty of Medicine, Zagazig University, Egypt.

³ Microbiology and Immunology Department, Faculty of Medicine, Zagazig University, Egypt.

⁴ Clinical Pathology Department, Faculty of medicine, Ain Shams University, Egypt.

⁵ Internal Medicine Department, Faculty of Medicine, Ain Shams University, Egypt.

⁶ Internal Medicine Department, Faculty of Medicine, Menofeya University, Egypt.

Corresponding author:
Maged Bahgat
email: halazanfaly
_2006@yahoo.com
mobile:
0020100088725

Received: 3/2/2011
Accepted after
revision: 10/7/2011

Keywords: auto-
antibodies ; non-B, non-
C; chronic hepatitis;
Egyptian.

Background and study aim: Autoimmune hepatitis (AIH) is a curable disease that is under studied in our locality in Egypt and it's role in causation of chronic liver disease is not well studied. This work aimed at evaluation of the pattern and clinical importance of an array of auto-antibodies in non-B, non-C chronic hepatitis Egyptian patients and to detect the prevalence and feature of autoimmune liver diseases (AILDs) in our locality and evaluate other causes of chronic non-B, non-C hepatitis in our patients.

Patients and methods : Between January 2007 to September 2009, 50 Egyptian patients with non-B non-C chronic hepatitis were enrolled in this study (18 males and 32 females). All patients were subjected to the following, full history taking, through clinical examination, viral markers (HBsAg, Anti-HCV, HBC Ab), liver function tests, serum protein electrophoresis, abdominal ultrasonographic examination, fine needle liver biopsy and histopathology examination and tests for autoimmune antibodies, ANA, ASMA, ALKM-I and AMA and measuring their titer.

INTRODUCTION

Autoimmune hepatitis (AIH) is a distinct group of acute and chronic necro-inflammatory disorder. Liver-related autoantibodies are crucial for the correct diagnosis and classification of autoimmune liver diseases (AILD), namely AIH types 1 and 2 (AIH-1 and 2), primary biliary cirrhosis (PBC), and the sclerosing cholangitis variants in adults and children. AIH-1 is specified by anti-nuclear antibody (ANA) and smooth muscle antibody (SMA). AIH-2 is specified by antibody

Results : Most patients were middle-age females (27.72±12.1) and the most common auto-antibodies detected in patients group were ANA (48%) followed by ASMA (44%), ALKM-1 (24%) and AMA (20%). Out of the 50 patients; 32 patients (64%) were diagnosed as AILDs and 16 patients (32%) were diagnosed as autoimmune hepatitis (AIH), most of them (10 patients) were classified as type I AIH (with ANA and/or ASM), 2 patients (4%) were classified as type II AIH (with LKM-1) and 4 patients (8%) could not be classified on the basis of routine antibodies profile. 16 patients (32%) were diagnosed as overlap syndrome (AIH with cholestatic feature with or without AMA positive sera).

Conclusion : The present study concluded that the distribution of autoantibodies in different group of patients revealed the difficulty to endorse the subclassification of patients of AIH depending on autoantibodies profiles. The role of AIH needs more studies in our locality as it's one of the curable liver diseases.

to liver kidney microsomal antigen type-1 (anti-LKM1) and anti-liver cytosol type 1 (anti-LC1). SMA, ANA and anti-LKM antibodies can be present in de-novo AIH following liver transplantation. PBC is specified by antimitochondrial antibodies (AMA) reacting with enzymes of the 2-oxo-acid dehydrogenase complexes (chiefly pyruvate dehydrogenase complex E2 subunit) [1]. Several studies clearly demonstrate that liver cell damage in autoimmune hepatitis (AIH) is mediated by autoimmune

reaction against normal constituents of the hepatocytes[2]. The presence of circulating auto-antibodies is the single most significant finding in AIH, the discovery of auto-antibodies directed against different cellular targets, including endoplasmic reticulum membrane proteins, nuclear antigens and cytosolic antigen has led to a suggested sub-classification of AIH based upon the presence of three specific autoantibody profiles[3].

In Egypt, where hepatitis C infection is the commonest liver disease among Egyptian patients, the other liver disorder like AILD are usually under studied and it's role in causation of chronic liver disease among Egyptians are not well studied and the true prevalence of autoimmune liver disorder in Egypt is not well know.

PATIENTS AND METHODS

This work was carried out on 50 patients with non-B non-C chronic hepatitis (the patients group) selected out from 795 chronic hepatitis patients attending Tropical Medicine and Microbiology & Immunology Departments, Faculty of Medicine, Zagazig University, Egypt, in the period from January 2007 to September 2009, including 18 males and 32 females attending Outpatient Clinic of Gastroenterology and Hepatology of Tropical Medicine Department. Informed consents were obtained from all patients.

The selected (50) patients with non-B non-C chronic hepatitis (after exclusion of B and C viral hepatitis by the serological methods and exclusion of drug and alcoholic induced hepatitis by history), were subjected to the following :

- A- Clinical examination.
- B- Routine investigations: urine analysis and stool examination, complete blood picture and kidney function tests.
- C- Serum protein electrophoresis : It was done to detect the hypergamma globulinaemia[4].
- D- Abdominal ultrasonography : For assessment of hepatobiliary system, spleen, portal system and kidneys.
- E- Liver biopsy and histopathological examination using sheathed trucut which is a cutting technique for liver biopsy and the specimen was obtained by aspiration.
- F- Serological examination for serum auto-antibodies and titres as follow: 10cc of venous blood were collected from each case, serum was separated, aliquoted and stored at -20°C till it used in the screening for serum auto-antibodies testing for : serum antinuclear

antibodies (ANA), anti-smooth muscle antibodies (ASMA), anti-liver kidney microsomal-1 antibodies (ALKM-1) and antimitochondrial antibodies (AMA).

The serological examination was done by indirect immunofluorescence (IFA) using autoimmune antibody screening test system containing Rat/liver/stomach/kidney substrate (Trinity Biotech PLC, Bray, county Wicklow, Ireland). Titres <1/20 were considered non-significant for each of the studied antibodies.

Additional tests were performed to special group of patients :

- 1- Serum ceruloplasmin, copper in serum and 24-hour urinary copper excretion to patients with suspicious of Wilson's disease.
- 2- L-E cells and ds-DNA to patients with suspicious of SLE, by latex agglutination.
- 3- Renal biopsy for patients with history suspecting glomerulonephritis.
- 4- α -1-antitrypsine level and serum iron concentration and ferritin concentration (Eletech Co., Germany) for cryptogenic chronic hepatitis patients.

Statistical Analysis :

Data were collected, checked, entered and statistically analyzed using Epi-Info version 6.0 software computer package. Data were expressed as mean \pm SD for quantitative variables, number and percentage for qualitative ones.

RESULTS

Fifty Egyptian patients with non-B non-C chronic hepatitis were selected out of 795 chronic hepatitis patients. The mean age of this patients was 39.72 ± 12.12 years, range (15-60 years). They were 32 female (64%) and 18 male (36%).

As a regard for laboratory findings all patients (100%) had elevated ALT (>41 u/L) and AST (>38 u/L) levels but 36 patients (72%) of them had elevated ALT more than 3 folds and 42 patients (84%) of them had elevated AST more than 3 folds. Total bilirubin was elevated more than 2 mg/dl in 44 patients (88%), direct bilirubin increased in 42 patients (84%). Hypoalbuminemia (<3.4 g/dl) was detected in 18 patients (36%), 2 cases of them were associated with albuminuria. Hypergammaglobulinaemia (γ -globuline >1.5 g/dl) was detected in 36 patients (72%), also prothrombin time was prolonged (>14 sec) in 28 patients (56%).

As a regard for histopathological findings by liver biopsy; all the studied patients (100%) showed

inflammatory reactions with chronic inflammatory cells predominate in portal tracts mostly of lymphocyte in 42 patients (84%), followed by plasma cells in 24 patients (48%) and finally P.N.Ls in 12 patients (24%). Piecemeal necrosis (interface hepatitis) was reported in 32 patients (64%), fibrosis was recorded in 36 patients (72%). As regard the liver parenchyma, disturbed architecture was seen in 12 patients (24%), hyperplastic kuppfer cells in 14 patients (28%), and cirrhotic nodules in 10 patients (20%). The liver cells showed different pathological changes, as ballooning in 16 patients (32%), moderate to marked steatosis in 14 patients (28%), hydropic changes and ground glass appearance in 4 patients (8%). On the other hand, findings suggestive cholestasis, bile duct proliferation and ductopenia were encountered among 18 patients (36%), 10 patients (20%) and 10 patients (20%) respectively (Table 1 & Figs. 1,2,3).

The auto-antibodies studied in our group of patients showed that 24 patients (48%) had ANA with statistically significant difference ($P=0.004$) regarding other auto-antibodies. Also, 22 patients (44%) had ASM auto-antibodies, 14 patients (63.4%) of them showed titer 1/40 with high statistically significant difference ($P<0.001$). As regard ALKM-1 auto-antibodies, it was reported in 12 patients (24%), 6 patients (50%) of them showed titer 1/40 with high statistically significant difference ($P<0.001$). On the other hand, 10 patients (20%) had AMA at titer 1/20 with high statistically significant difference ($P<0.001$) when compared with other auto-antibodies (Table 2).

As a regard for the suspected etiological diagnosis, 16 patients (32%) out of 50 patients were diagnosed as AIH, most of them (10 patients "20%") was of type I. While type II AIH were diagnosed in 2 patients (4%) only, while 4 patients (8%) with unclassified AIH were also reported, and 16 patients (32%) were diagnosed as overlap syndrome.

On the other hand, other chronic liver disorders such as Wilson's disease and glycogen storage disease were the least reported suspected diagnosis as each of them was encountered among 2 patients (4%). Also 8 patients (16%) were diagnosed as a cases of cryptogenic chronic hepatitis and 6 patients (12%) were diagnosed as non-alcoholic steato-hepatitis (NASH) (Table 3).

AMA positive overlap syndrome was more common in patients with age group 20-40 years (8

out of 22 patients) (36.4%). While only 4 out of 14 patients (28.6%) were less than 20 years had overlap syndrome with AMA negative. All patients with NASH were of age group 20-40 years. Also ANA and ALKM-1 were more common in the same age group; 12 patients (50%) and 8 patients (66.7%) respectively. Ten female patients out of 32 (31.25%) had AIH type I which is of statistically significant difference ($P=0.02$). On the other hand, 6 male patients out of 18 (33.3%) had cryptogenic chronic hepatitis with statistically significant difference ($P=0.035$). A part from these difference, there was no statistically significant difference between sex distribution and diagnosis. Auto-antibodies are more common in female than in male patients. All patients with AMA positive overlap syndrome had hyperbilirubinemia and increased alkaline phosphatase more than 3 folds that consistent with cholestatic pattern with statistically significant difference ($P=0.01$). There is no statistically significant difference between the studied auto-antibodies and the level of serum bilirubin, serum albumin, gamma globulin, transaminase, alkaline phosphatase or prothrombin time and I.N.R (Table 4). There was high statistically significant difference in the differentiation of the cells in portal tract among our group of patients ($P<0.001$). All patients with overlap syndrome with AMA positive had cholestasis with high statistically significant difference ($P<0.001$). Eight patients (80%) of them had ductopenia with high statistically significant difference ($P<0.001$). On the other hand, bile duct proliferation was reported among 4 patients out of 6 with overlap syndrome with AMA negative with statistically significant difference ($P=0.004$). Twenty patients (90.9%) of the patients who were positive for ASM autoantibody had lymphocytes in portal tracts ($P=0.02$). However, 6 (50%) of ALKM-1 positive cases had P.N.Ls in liver biopsy with statistically significant difference ($P=0.02$). As regard bile ducts and cholestatic features, all patients with AMA positive showed features of cholestasis (Figs. 1,2,3,4).

Both types of AIH have similar course and outcome. In contrast to the unclassified type of AIH which had more advanced clinical manifestation, as 50% of them had shrunken liver and 50% had history of hematemesis and melena. Detection of AMA in AIH might identify a subset of patients at risk of developing hepatic/cholestatic syndrome.

Table (1) : Histopathological findings among the studied groups of patients.

	N	%
Portal tracts :		
Thickened	4	8.0
Main cells : Lymphocytes	42	84.0
Plasma cells	24	48.0
Polymorphonuclear leucocytes (P.N.Ls)	12	24.0
Fibrosis	36	72.0
Interface hepatitis	32	64.0
Parenchyma :		
Disturbed architecture	12	24.0
Hyperplastic kuppfer cells	14	28.0
M.N cells and lymphocytes	6	12.0
Fibrosis	14	28.0
Cirrhotic nodules	10	20.0
Collapse	4	8.0
Hepatocytes :		
Ballooning	16	32.0
Steatosis	14	28.0
Hydropic changes	4	8.0
Ground glass cells	4	8.0
Round bland nuclei	2	4.0
Cholestatic features and bile ducts:		
Deposite of orcein +ve copper and protein granules	2	4.0
Peripheral xanthomatous changes and pseudoglandular pattern	2	4.0
Cholestasis	18	36.0
Proliferation of bile ducts	10	20.0
Ductopenia	10	20.0

Table (2) : Titre of auto-antibodies among the studied groups of patients

Titre of auto-antibodies	Total No.		1/20 +		1/40 ++		1/80 +++		X ²	P
	No	%	No	%	No	%	No	%		
ANA	24	48.0	16	66.7	6	25.0	2	8.3	3.03	>0.05 NS
ASMA	22	44.0	8	36.4	14	63.4	0	0.0	10.05	<0.01 Sig.*
ALKM-1	12	24.0	2	16.7	6	50	4	33.3	14.07	<0.001 HS**
AMA	10	20.0	10	100	0	0.0	0	0.0	10.42	<0.001 HS**
X ²	13.19		19.41		14.68		12.06			
P	0.004 Sig.*		<0.001 HS**		<0.001 HS**		<0.01 Sig.*			

Table (3) : Classification of the patients according to etiological diagnosis

Diagnosis	Total No	%
Autoimmune hepatitis :	16	32.0
AIH type I	10	20.0
AIH type II	2	4.0
Unclassified AIH	4	8.0
Overlap syndrome :	16	32.0
AIH with AMA +ve	10	20.0
AIH with AMA -ve	6	12.0
Cryptogenic chronic hepatitis	8	16.0
Wilson's disease	2	4.0
Non-alcoholic steatohepatitis (NASH)	6	12.0
Glycogen storage disease	2	4.0

Table (4) : Relationship between liver function tests and auto-antibodies among the studied groups of patients

Autoantibodies Parameter of liver function test	N	ANA N = 24		ASM N = 22		ALKM-1 N = 12		AMA N = 10		X ²	P
		N	%	N	%	N	%	N	%		
Hyperbilirubinaemia (jaundice)	44	24	54.5	22	50	12	27.3	10	22.7	0.0	1.0 NS
- Cholestatic	22	16	72.7	14	63.6	8	36.4	10	45.45	4.95	0.17 NS
- Non-cholestatic	22	8	36.4	8	36.36	4	18.18	-	0	4.95	0.17 NS
Hypoalbuminaemia	18	10	55.55	10	55.55	4	22.2	2	11.1	2.14	0.54 NS
Hypergammaglobuline.	36	24	66.7	22	61.1	12	33.3	10	27.8	0.0	1.0 NS
ALT >3 folds	36	16	44.4	18	50	10	27.8	8	22.2	2.02	0.56 NS
AST >3 folds	42	22	52.4	20	47.6	10	23.8	10	23.8	1.89	0.59 NS
↑ Alkaline phosphatase	28	18	64.3	16	57.14	10	35.7	10	35.7	3.59	0.3 NS
Prolonged prothrombin time	28	14	50	16	57.14	8	28.6	6	21.4	1.16	0.76 NS

Table (5) : Distribution of histopathological findings in the studied groups

Histopathological findings	Diagnosis N	Autoimmune hepatitis						Overlap syndrome				Cryptogenic Ch. hepatitis		Wilson's disease		NASH		Glycogen storage disease		X ²	P
		Type I N=10		Type II N=2		Type ? N=4		AMA +ve N=10		AMA -ve N=6		N=2		N=6		N=2					
		N	%	N	%	N	%	N	%	N	%	N	%	N	%	N	%				
Portal tracts																					
Thickened	4	-	-	-	-	-	-	-	4	66.7	-	-	-	-	-	-	-	-	-	31.8	<0.001HS**
Main cells :																					
Lymphocytes	42	10	100	-	-	4	100	6	60	6	100	8	100	2	100	6	100	2	100	27.27	<0.001HS**
Plasma cells	24	4	40	2	100	4	100	8	80	6	100	-	-	-	-	-	-	-	-	33.9	<0.001HS**
PNLs	12	-	-	2	100	-	-	4	40	-	-	-	-	-	-	6	100	-	-	36.8	<0.001HS**
Fibrosis	36	6	60	2	100	4	100	10	100	6	100	8	100	-	-	-	-	-	-	38.1	<0.001HS**
Interface hepatitis	32	8	80	2	100	4	100	6	60	4	66.7	6	75	2	100	-	-	-	-	20.34	0.009 Sig.*
Parenchyma																					
Disturbed architecture	12	2	20			2	50	2	20	-	-	4	50	2	100	-	-	-	-	16.01	0.04 Sig.*
Hyperplastic kuppfer cells	14	2	20			2	50	4	40	2	33.3	4	50	-	-	-	-	-	-	8.66	0.32 NS
MN cells and lymphocytes	6	2	20			-	-	2	20	-	-	-	-	2	100	-	-	-	-	19.7	0.01 Sig.*
Fibrosis	14	2	20			4	100	4	40	-	-	2	25	2	100	-	-	-	-	22.7	0.003 Sig.*
Cirrhotic nodules	10	4	40			2	50	-	-	-	-	2	25	2	100	-	-	-	-	19.38	0.01 Sig.*
Collapse	4	-	-			-	-	-	-	-	-	2	25	2	100	-	-	-	-	29.6	0.001 HS**
Hepatocytes																					
Ballooning	16	4	40					6	60	4	66.7	2	25	-	-	-	-	-	-	14.92	0.06 NS
Steatosis	14	8	80					-	-	-	-	-	-	-	6	100	-	-	-	42.06	0.001 HS**
Hydropic changes	4	-	-					-	-	-	-	4	50	-	-	-	-	-	-	17.26	0.02 Sig.*
Ground glass cells	4	-	-					-	-	-	-	4	50	-	-	-	-	-	-	22.8	0.003 Sig.*
Round bland nuclei	2	-	-					-	-	-	-	-	-	-	-	2	100	-	-	50	<0.001HS**
Cholestatic features and bile ducts :																					
Deposition of orcein +ve copper & protein granules	2	-	-											2	100					50	<0.001HS**
Peripheral xanthomatous changes and pseudoglandular pattern	2	-	-					2	20	-	-									8.3	0.4 NS
Cholestasis	18	-	-					10	100	6	100	2	25							43.4	<0.001HS**
Ductopenia	10	-	-					8	80	2	33.3	-	-							43.4	<0.001HS**
Proliferation of bile ducts	10	-	-					2	20	4	66.7	2	25	2	100					22.29	0.004 Sig.*

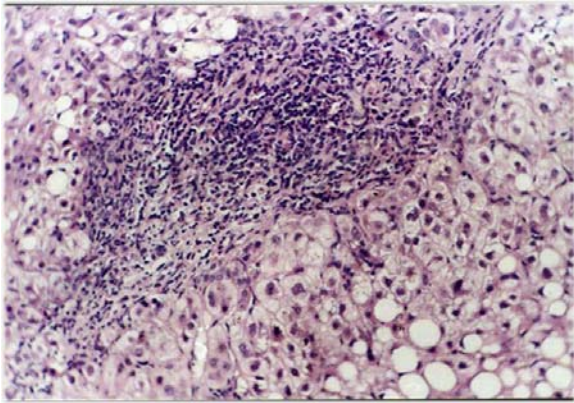

Fig. (1) : Hepatocyte showing marked ballooning and marked steatosis, there is marked portal lymphocytic and polymorphonuclear leucocyte infiltration with moderate piecemeal necrosis (autoimmune hepatitis) (H & E x 200)

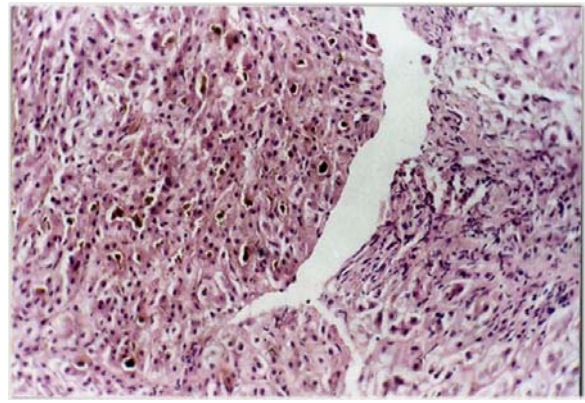

Fig. (2) : Liver tissue showing disturbed architecture with hydropic changes. Portal tract showing moderate lymphocytic infiltration with moderate piecemeal necrosis and ductopenia and marked cholestasis (overlap syndrome AMA +ve) (H & E x 200)

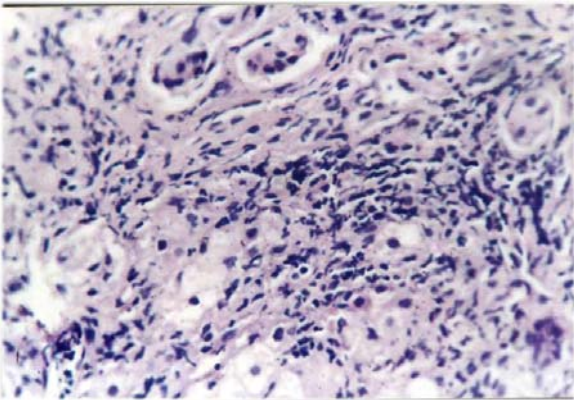

Fig. (3): Hepatocytes showing moderate ballooning, the portal areas revealed marked lymphocytes infiltration with piecemeal necrosis and proliferation of bile ducts (overlap syndrome AMA -ve) (H & E x 400)

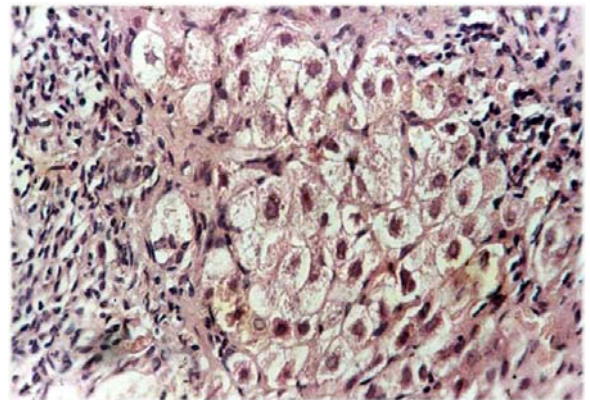

Fig. (4) : Moderate ballooning of hepatocytes, there are ground glass cells, the portal areas revealed chronic inflammatory cells mainly lymphocytes with marked fibrosis and proliferation of bile ducts (cryptogenic chronic hepatitis) (H & E x 400)

DISCUSSION

AIH has been defined as "an unresolving, predominantly periportal hepatitis, usually with hypergammaglobulinemia and tissue auto-antibodies, which is responsive to immunosuppressive therapy in most cases." It is a relatively rare disorder, with a preponderance of female patients, that can present at any age (although onset in most cases is after 40 years of age)[5].

It is one entity of the heterogeneous syndrome of chronic hepatitis, the true prevalence of AIH among the countries in the world are not well known, especially in countries in which viral hepatitis B and C are endemic, and the presence of circulating auto-antibodies is the single most

significant finding in AIH and they are the key for diagnosis[6].

In the present study, measurement of auto antibodies in the sera of AILD patients revealed that 24 patients (48%) were positive for ANA, 22 patients (44%) were positive for ASMA, 12 patients (24%) were positive for LKM-1 antibody and 10 patients (20%) were positive for AMA. This measurements reflected the significant serum levels of autoantibodies. This result is in contrast with the study which was carried out in upper Egypt by El-Sayed et al.[7] who found that LKM-1 autoantibody was the most common autoantibody detected in patients serum (62.5%). This discrepancy is due to the difference in selective criteria, as they studied serum autoantibodies with

inclusion of HCV, HBV and AILD in studied patients.

Classification of patients in the present study according to the etiological diagnosis revealed that, out of the Egyptian 50 patients with non-B, non-C chronic hepatitis 32 (64%) were diagnosed as AILDs, 16 patients (32%) of them were diagnosed as AIH, most of them; 10 patients (62.5%) were classified as type I AIH, with positive ANA and/or ASMA, 2 patients (12.5%) were classified as type 2 AIH, with positive ALKM-1, but 4 patients (25%) could not be classified on the bases of available autoantibodies profiles. Overlap syndrome (hepatitis and cholestatic AILD) with or without AMA was diagnosed in 16 patients (32%), 10 patients of them (62.5%) had AMA positive and 6 patients (37.5%) were AMA negative. So, the prevalence of AILDs in our area was about 40.2/100000, half of them were of AIH, mostly of AIH type I and the other half was of overlap syndrome mostly with AMA positive sera. In comparison with prevalence of AILDs among various countries in the world, it was 1.9/100.000 in North America[8], 16.9/100.000 in Europe[9], 14/100.000, 5.6%, 2% in India[10].

Most AIH type I patients were of age around forty years, and patients with unclassified AIH were in peri-pubertally 50% and another 50% were between the fourth and sixth decades. This finding is in concordance with other study[11], they reported that AIH is disease of young especially women. On the other hand, Mc Farlane[5] reported that most cases of AIH reported in two peaks of onset: peripubertally and between fourth and sixth decades of life. However the point of controversy is the age of AIH type II patients, which is predominantly affects the children[11,12], while in the present study, patients were adults, this in agreement with Czaja et al.[13].

In the present study, biochemical liver tests (LFT) typically showed a "hepatitic" (with or without cholestatic) pattern of abnormalities, as serum aminotransferase activity and bilirubin concentrations varied widely from very mildly abnormal to more than 50 fold rise the upper normal limits in all patients with AILDs and cryptogenic chronic hepatitis, but the hyperbilirubinemia is notably cholestatic in all patients (100%) with overlap syndromes, as it was associated with alkaline phosphatase elevation more than 3 time the upper normal limit. This observation is in coincidence with many other studies[14,15,16], they classified overlap syndrome as an

"intermediate level between cholestatic form of AIH or hepatic form of cholestatic syndromes".

The hypergammaglobulinemia, which is the most reliable laboratory parameter in AILDs, was increased in this study in all patients with AILDs and much higher value were observed in type I AIH with average 2.5 g/dl, when compared to other types of AILDs, this observation also recorded by Porta and Squires [16,17].

There was no statistically significant difference between the degree of liver function impairment and the presence of specific auto-antibody, indicating that these auto-antibodies should be used for diagnostic purpose only and they do not correlate with disease severity and activity and also similar to that as reported by Luxon[18].

In the present study, histopathological examination of AIH group showed that, interface hepatitis was the main feature, the inflammatory activity within and around the portal tracts predominated over the lobular changes with aggregation of lymphocytes, plasma cells and polymorphonuclear cells in the portal tract or periportal area. This periportal inflammatory cell infiltration present without bile duct damage. This was coincides with that of other study[19]. As regard overlap syndrome, mixed cholestatic and hepatocellular features were found in them which supported the clinical diagnosis of overlap syndrome. The histologic features in overlap group comprised of cholestasis in 100% of patients, ductopenia in 10 patients (62.5%), proliferation of bile ducts in 6 patients (37.5%) and peripheral xanthomatous changes and pseudoglandular pattern in 2 patients (12.5%) which coincidence with others[19,20].

In the present study, measurement of numbers and titres of each autoantibody in each group of studied patients revealed that, although ANA was found in large number of patients with overlap syndrome (AMA positive and AMA negative) in 10 patients (100%) and 4 patients (66.7%) respectively, it was detected in low titre (1/20) in all of them, compared to its presence in high titre in patients with AIH especially in AIH type I. ALKM-1 was detected in high titre in 100% of patients with AIH type 2 (1/80), also it was found in AMA positive patients and it was not present in AMA negative patients. However, AMA reactivity may be false because of confusion with ALKM-1 by indirect immuno-fluorescence as proposed[21].

In this work, distribution of auto-antibodies among each group of studied patients arised question

about 4 patients who cannot be classified according to auto-antibody profiles, as 2 of these patients had (ANA, ASM and LKM-1) and the other two had (ASM and LKM-1). Also, among 6 AMA positive overlap syndrome patients, 4 of them had 4 autoantibodies (ANA, ASM, LKM-1 and AMA) and the other 2 patients showed 3 autoanti-bodies (ANA, LKM-1 and AMA).

So, although the autoantibodies serve mainly as a marker of disease and key for diagnosis, but there is still a long way to go, as many authors considering the problems with definition of AIH and relation to stage of disease, overlap and/or coexistence among autoimmune diseases, and distinction of possible subtypes, suggested the necessity of further characterization of autoantibodies relevant for AIH and a better pathophysiological understanding will allow subclassification on the basis of etiopathogenesis[22]. So, as the classification of patients according to auto-antibody profiles and/or different immuno-genetic markers is a controversial area with some authorities recommending various subdivisions of AIH along these lines[23,24].

So characterization of other auto-antibodies in the future rather than the conventional auto-antibodies may facilitate reclassification of patients from cryptogenic chronic hepatitis to AIH.

Conflicts of interest: Non declared.

Funding: Non

Ethical approval: Approved.

REFERENCES

- Bogdanos DP, Invernizzi P, Mackay IR, Vergani. Autoimmune liver serology: current diagnostic and clinical challenges. *World J Gastroenterol.* 2008 Jun 7;14(21):3374-87
- Medina J, Garcia-Buey L, Moreno-Otero R. Review article : Immuno-pathogenetic and therapeutic aspects of autoimmune hepatitis. *Aliment Pharmacol Ther* 2003, 17(1) : 1-8.
- Manns MP and Strassburg CP . Autoimmune hepatitis: clinical challenges. *Gastroenterology* 2001; 120 : 1502-1509.
- Dacie JV and Lewis SM . In : *Practical haematology* 5th ed.; 1984, 1-19.
- McFarlane IG. Autoimmune hepatitis. Diagnostic criteria, sub-classification and clinical features. *Clin Liver Dis* 2002; 6(3) : 317-333
- Teufel A, Galle PR, Kanzler S . Update on autoimmune hepatitis. *World J Gastroenterol.* 2009 Mar 7;15(9):1035-41
- El-Sayed AA, Hassan A, Mahmoud K . Comparison of prevalence and characteristic features of autoimmune liver diseases among various countries in the world (North Africa). Internal Medicine Dept. Sohag Faculty of Medicine, South Valley Univ., Sohag, Egypt, 2002.
- Boberg KM . Prevalence and epidemiology of autoimmune hepatitis. *Clin Liver Dis* 2002; 6(3) : 347-59
- Bianchi FB . Comparison of prevalence and features of autoimmune liver diseases (AILD) among various countries in the world: Europe, 2002, <http://www.knt-ec.com/event/icim/abstract/GPI.htm/-17k>
- Choudhuri G, Somani S, Cs B, Kumar A. Autoimmune liver disease in India. *J of Indian Gastroenterology* 2002; 8-1519.
- Mieli-Vergani G and Mieli-Vergani D . Autoimmune liver disease in children. *Ann Acad Med Singapore* 2003; 32(2) : 239-43.
- Vogel A, Wedemeyer H, Manns MP, Strassburg CP . Autoimmune hepatitis and overlap syndromes. *J Gastroenterol Hepatol.* 2002 Dec;17 Suppl 3:S389-98
- Czaja AJ and Manns MP. Advances in the diagnosis, pathogenesis, and management of autoimmune hepatitis. *Gastroenterology* 2010 Jul;139(1):58-72.e4. Epub 2010
- Durazzo M, Premoli A, Fagoonee S, Pellicano R Overlap syndromes of auto-immune hepatitis : What is know far?. *Dig Dis Sci* 2003; 48(3) : 423-30
- Porta G . Autoimmune hepatitis. *J Pediatr (Rio J)* 2000; 76: S181-S186.
- Squires RH Jr . *Curr Gastroenterol Rep.* 2004 Jun; 6(3) : 225-30.
- Strassburg CP and Manns MP . Treatment of autoimmune hepatitis. *Semin Liver Dis.* 2009 Aug;29(3):273-85. Epub 2009
- Luxon BA . Autoimmune hepatitis. Making sense of all those antibodies. *Post Grad Med* 2003; 114(1): 79-82, 85-88.
- Carpenter HA and Czaja AJ . The role of histologic evaluation in the diagnosis and management of autoimmune hepatitis and its variants. *Clin Liver Dis* 2002; 6(3): 397-417.
- Strassburg CP and Manns MP . Transition of care between pediatric and adult gastro-enterology. Autoimmune hepatitis. *Best Pract Res Clin Gastroenterol* 2003; 17(2) : 291.
- Lüth S, Weiler-Normann C, Schramm C, Lohse AW : Autoimmune liver diseases. *Internist (Berl)* 2009 Mar;50(3):310-7.
- Maggs J, Cullen S. Management of auto-immune liver disease. *Minerva Gastroenterol Dietol.* 2009 Jun;55(2):173-206
- Ferreira AR, Roquete ML, Penna FJ, Toppa NH. Autoimmune hepatitis in children and adolescents : Clinical study, diagnosis and therapeutic response. *J Pediatr (Rio J)* 2002; 78(4) : 309-314.
- Kanzler S, Weidemann C, Gerken G ,Lohr HF,Galle PR ,Meyer zum Buschenfelde KH ,Lohse AW. Clinical significance of autoantibodies to soluble liver antigen in autoimmune hepatitis. *J Hepatol* 1999; 31: 635-40.